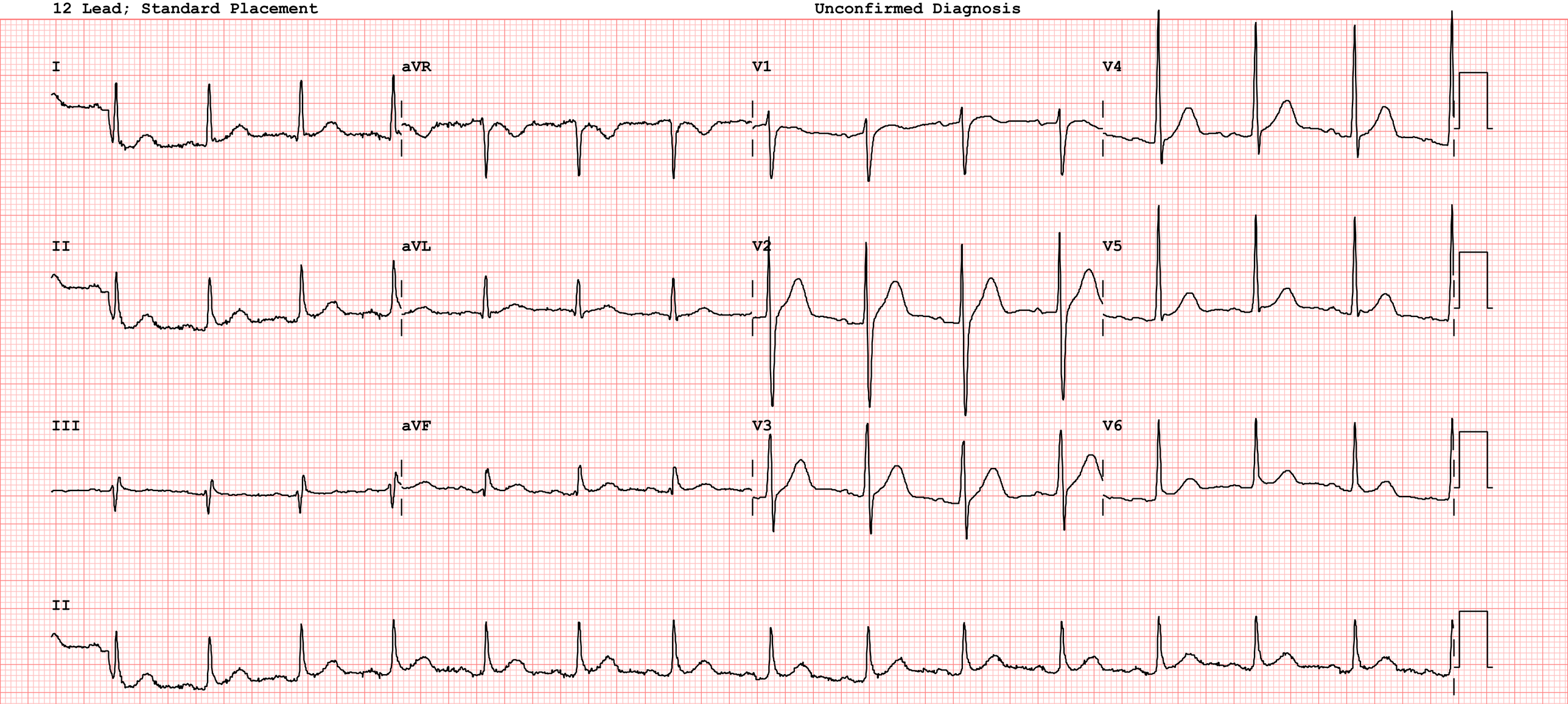
AKARAPU VENKATESHWARLU 12/12/2024 15:23:54

45 Years Male SRINIVASA HEART CENTRE,HNK,WGL.

Rate	88	. SINUS RHYTHM	normal P axis, V-rate 50- 99
RR	682	. CONSIDER LEFT VENTRICULAR HYPERTROPHY	(S V1/V2+R V5/V6) >3.50mV
PR	168	. ST ELEV, PROBABLE NORMAL EARLY REPOL PATTERN	ST elevation, age<55
QRSD	87		
QT	360		
QTcB	436		
QTcF	409		
--AXIS--			
P	-23		
QRS	34		
T	30		

- ABNORMAL ECG -

12 Lead; Standard Placement Unconfirmed Diagnosis



Device: Speed: 25 mm/sec Limb: 10 mm/mV Chest: 10.0 mm/mV F 60~ 0.15-150 Hz 100B CL P?